



INSTITUTE FOR
PODIATRIC PATHOLOGY

PATIENT INFORMATION

EXAMPLE PATIENT

Sex: Female
D.O.B. / Age: 01/06/57 (52)
Patient ID: 0
Patient Phone: 333-444-5555

PHYSICIAN INFORMATION

EXAMPLE CASE, DPM
123 MAIN ST.
ANYTOWN, USA 33333
1112223333 / 1112224444

SPECIMEN INFORMATION

Collected: 03/17/13

Received: 03/18/13

Reported: 03/19/13

Accession #: **IP00-01**

PODIATRIC PATHOLOGY REPORT

PHOTOMICROGRAPH(S)



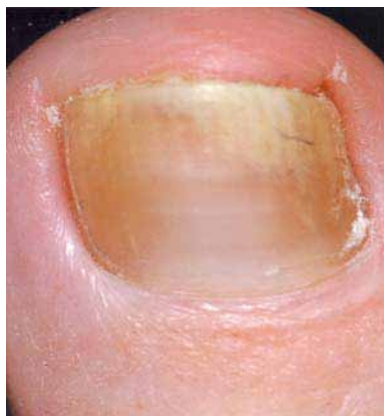

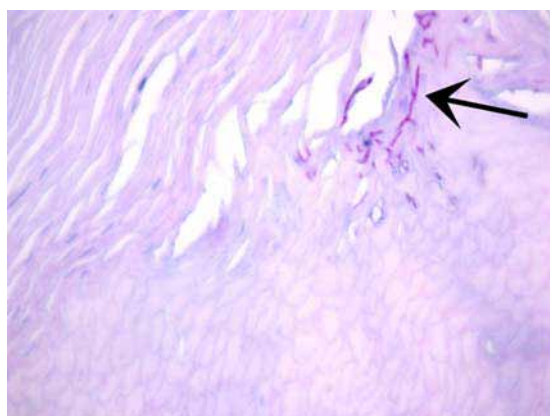

RESULTS

DIAGNOSIS:

NAIL PLATE AND ATTACHED SUPERFICIAL NAILBED, LEFT HALLUX, BIOPSY -

- ONYCHOMYCOSIS

- MODERATE FUNGAL GROWTH IS OBSERVED WITHIN NAILBED/PLATE KERATIN.

Note: Fungal elements with features *most characteristic of dermatophytes*, (*T. rubrum* / *T. mentagrophytes* / *E. floccosum*), are demonstrated with the use of a periodic acid-Schiff (PAS) reaction. In our experience, in the overwhelming majority of such cases, *T. rubrum* is the offending organism.

ELECTRONIC SIGNATURE

CLINICAL INFORMATION

LEFT HALLUX - NAIL DYSTROPHY (Onychomycosis / Psoriasis / Trauma) - PAS with histopathologic examination (recommended)

SPECIMEN DATA

GROSS DESCRIPTION:

Received is an irregular portion of tissue 0.9 cm; submitted complete.

MICROSCOPIC DESCRIPTION:

Sections demonstrate a compact orthokeratotic nail plate in association with marked nailbed orthokeratotic and parakeratotic hyperkeratosis. A PAS reaction demonstrates delicate fungal hyphae within loose keratin of the nail unit. Neither macroconidia nor predominance of microconidia is seen.

CPT Codes: 88305,88312

Institute for Podiatric Pathology
Lab Contact Information Here

****FINAL REPORT****

DERMPATH
DIAGNOSTICS

Page: 1 of 1

DPL-051-0013